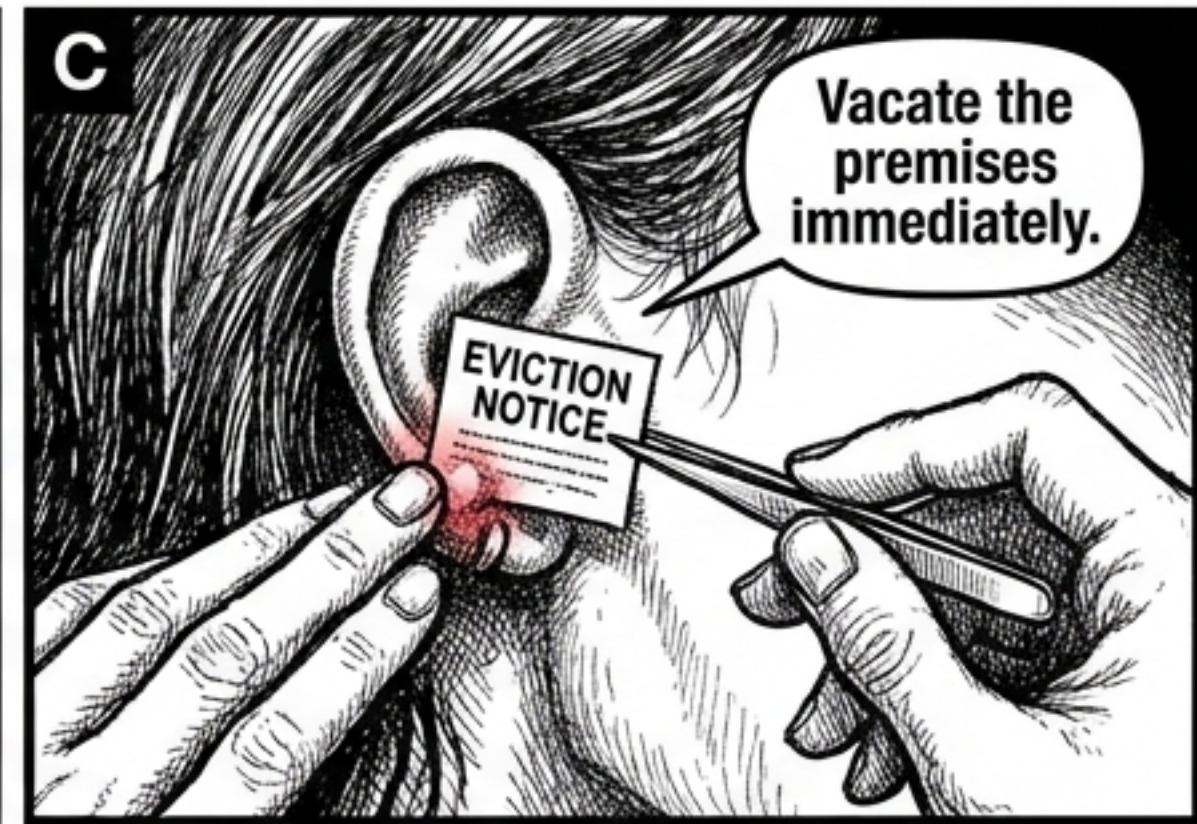




Disrupted fistula formation leads to chronically inflamed piercings and persistent irritation bumps.
The irritation bump challenged the eviction notice in small claims court.