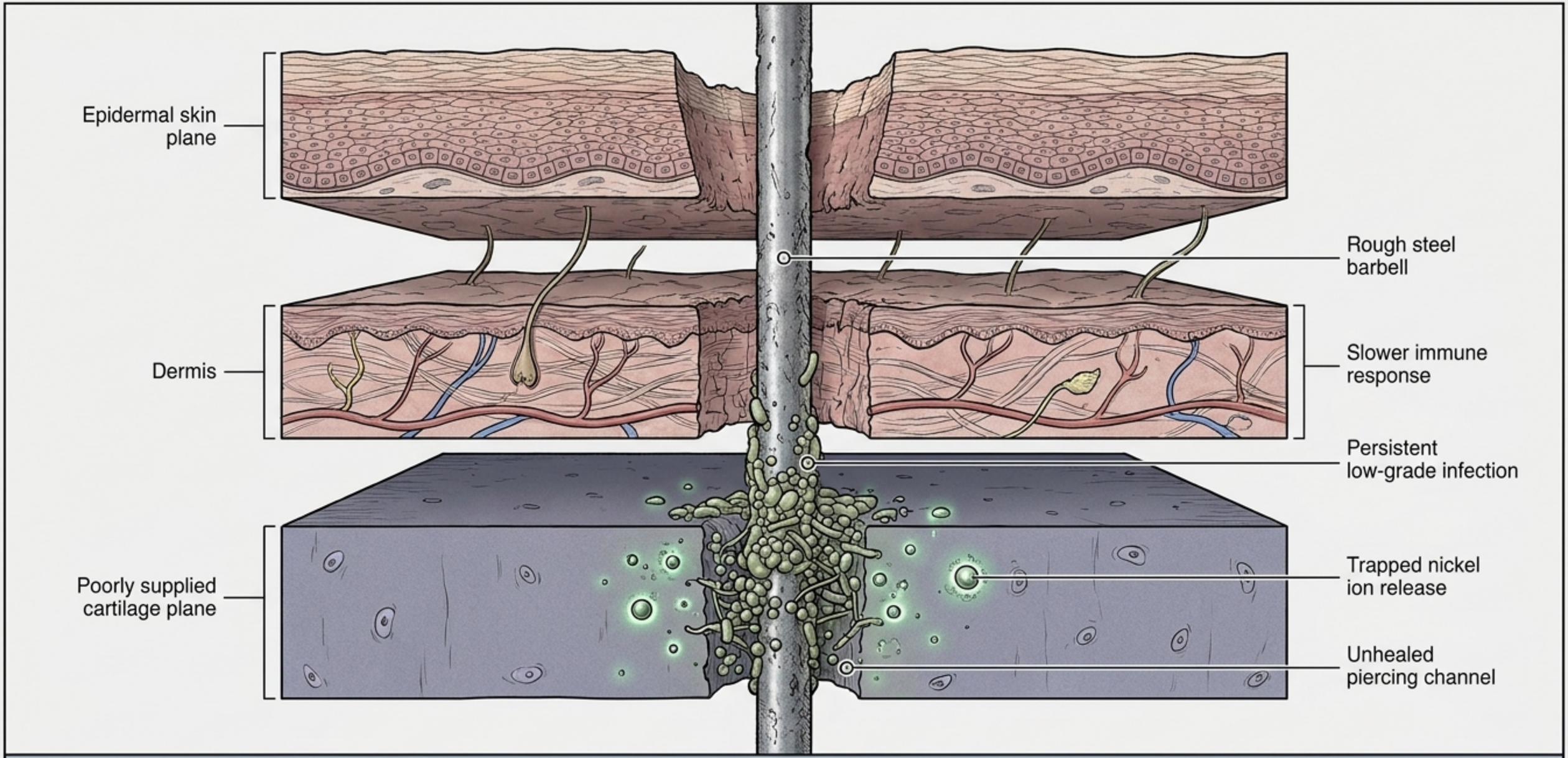

Cartilage lacks the blood supply necessary to mount an effective immune response against biofilm and nickel.

THE WORST-CASE OUTCOME