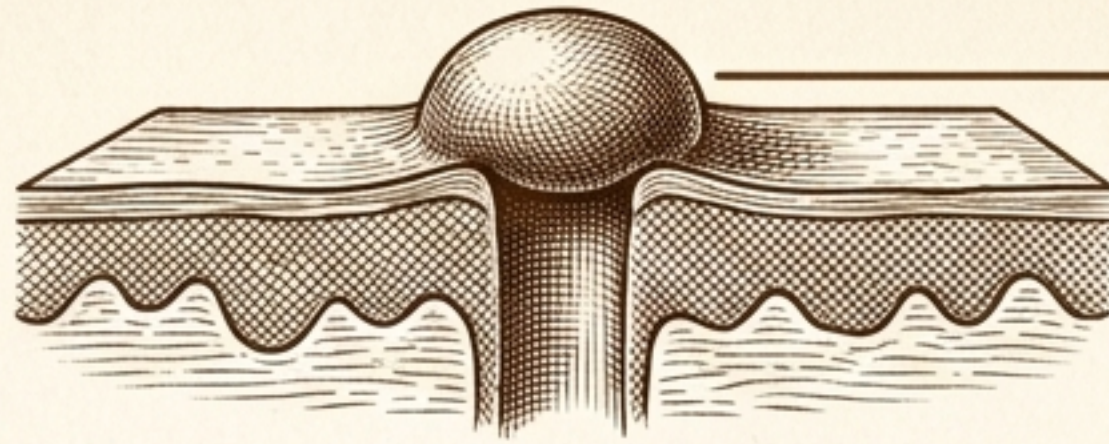
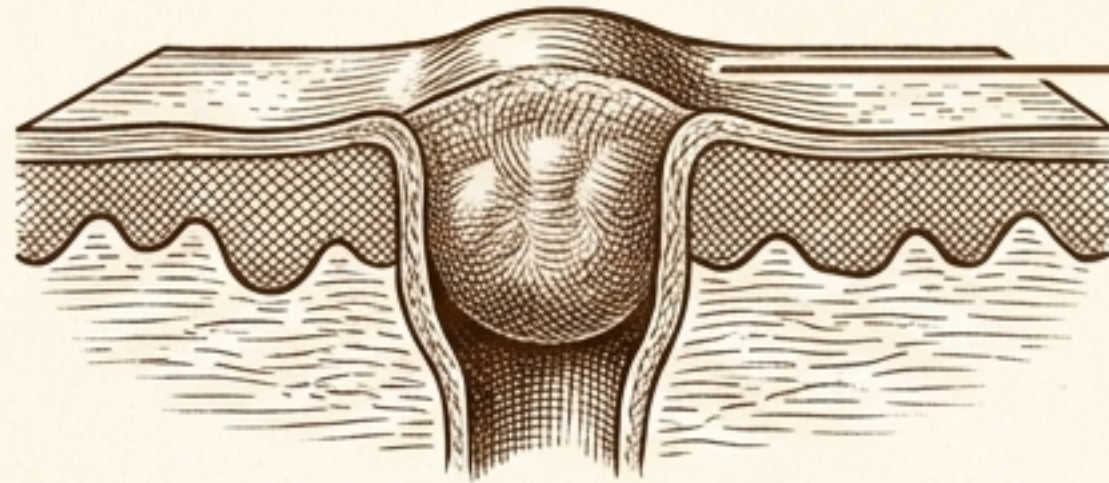
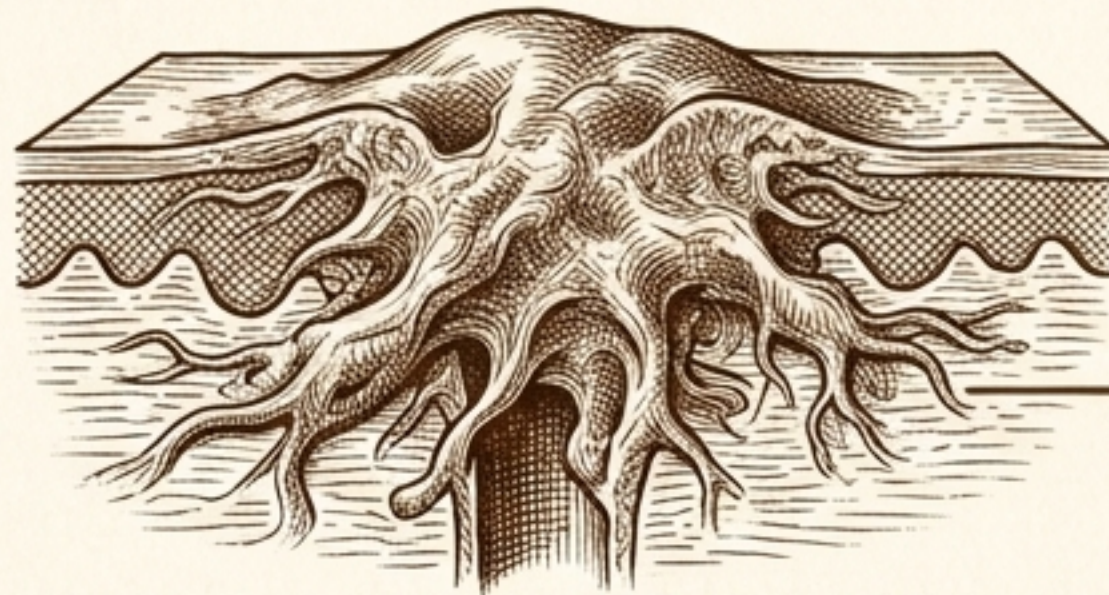




Irritation bumps sit upon exit holes.



Hypertrophic scars remain within wound boundaries.



True keloids invade surrounding healthy skin.

Growth patterns differentiate the three lesions.

Assessing the original wound boundary is critical for correct dermatological diagnosis.
NEVER ATTEMPT TO TREAT INVASIVE KELOIDS.